

ultrasound guided regional nerve block.pdf

FREE PDF DOWNLOAD

NOW!!!

Source #2:

ultrasound guided regional nerve block.pdf

FREE PDF DOWNLOAD

12 RESULTS

Ultrasound-Guided Saphenous Nerve Block - NYSORA

www.nysora.com/.../3059-ultrasound-guided-saphenous-nerve-block.html

Figure 2: (A) Transducer and needle position for a saphenous nerve block at the level of the mid thigh. (B) Ultrasound anatomy demonstrating saphenous nerve (SaN) in ...

Ultrasound-Guided Femoral Nerve Block - NYSORA

www.nysora.com/.../3120-ultrasound-guided-femoral-nerve-block.html

Ultrasound-Guided Femoral Nerve Block ... Orientation begins with the identification of the pulsating femoral artery at the level of the inguinal crease.

Neuraxiom Ultrasound Guided Nerve Blocks

www.neuraxiom.com

The Adductor Canal Block of the Femoral Nerve. Lately, there has been interest in a variation of the femoral nerve block at the adductor canal for total knee ...

Ultrasound for Regional Anesthesia

www.usra.ca

Regional Anesthesia Ultrasound has become a recent "standard" to perform regional anesthesia. This website features single shot and continuous nerve block techniques.

[VIDEO] Ultrasound-Guided Saphenous Nerve Block - [â€¦](#)



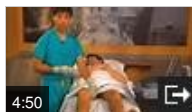

www.youtube.com/watch?v=m1pl48D3lk

Dec 04, 2010 · This intellectual property belongs to SonoSite, Inc. ... This feature is not available right now. Please try again later.

[VIDEO] Ultrasound-Guided Greater Occipital Nerve Block - [â€¦](#)



www.youtube.com/watch?v=LrAknsAhfIU

Dec 03, 2010 · Pain Medicine - Greater Occipital Nerve, Third Occipital Nerve and Cervical Plexus - Duration: 12:12. Regional Anesthesia 2,205 views

Highland EM Ultrasound Fueled pain management

highlandultrasound.com

Neck . earlobe lacerations neck lacerations / I&D IJ line placement. Upper Extremity. clavicle fracture AC separation shoulder dislocation elbow dislocation

[PDF] Ultrasound-Guided Continuous Oblique Subcostal [â€¦](#)

www.csen.com/Hebbard.pdf

Copyright © 2010 American Society of Regional Anesthesia and Pain Medicine. Unauthorized reproduction of this article is prohibited. Ultrasound-Guided Continuous ...